

Pictorial Quiz

Maliha Mohsin

Case scenario

A 9-year-old boy presented with complain of chipping of teeth and generalized sensitivity to hot and cold exposure resulting in poor appetite. on examination intra oral, there was no carious lesions found in any tooth. There was generalized brownish yellow / creamy discoloration of teeth. Central Incisors were chipped off and gave should-

ering appearance. Minor open bite was also present when teeth were in occlusion. On examination patient had a moderate oral hygiene, brushed once daily and occasionally encountered bleeding while brushing. His family history stated that his father and younger sister also have chipped off teeth from an early age.

What is your probable diagnosis?



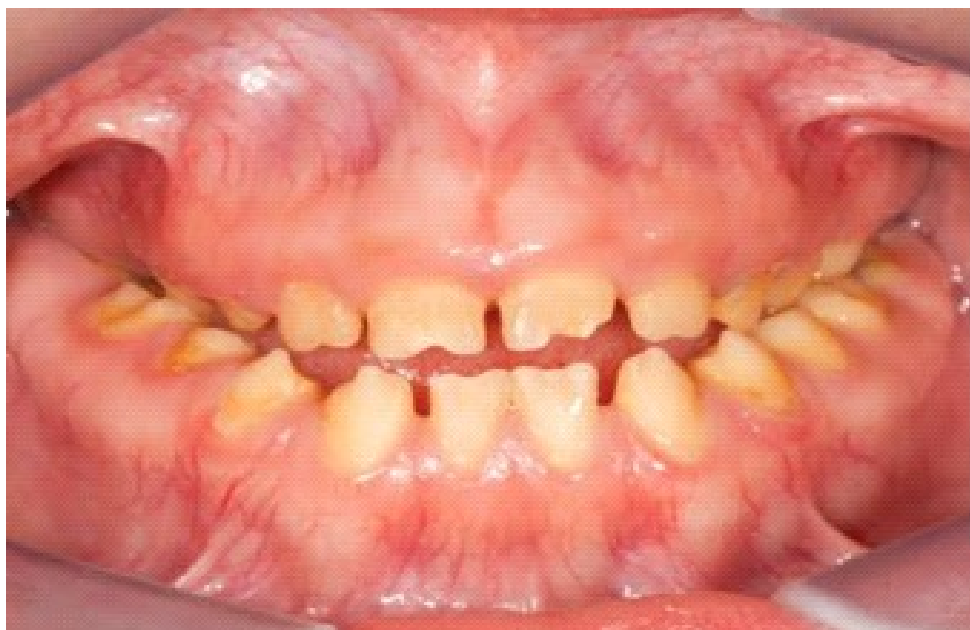

Answer for pictorial quiz: Hypocalcified Amelogenesis Imperfecta

House officer, Karachi Medical and Dental College.
Email: malihamohsin99@gmail.com

Answer on Page



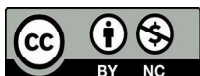

This open-access article distributed under the terms of the Creative Commons Attribution NonCommercial 4.0 License (CC BY-NC 4.0). To view a copy of this license, visit <http://creativecommons.org/licenses/by-nc/4.0/>